



A Case Study



Precis. Nanomed. 2023, 6(4):1179-1190

## Supporting information

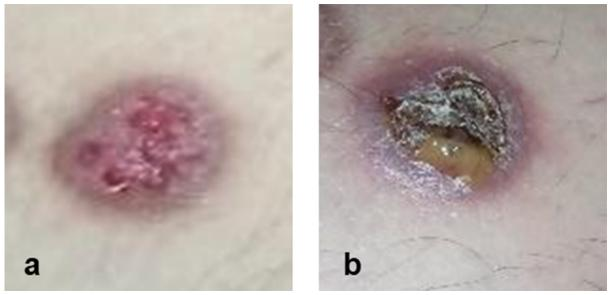

Supporting Figure 1. Images of Lesion 1 *a*) at the end of the pre-treatment and *b*) 21 days after the end of the pre-treatment. Pre-treatment involved the administration of Glucantime and Amphotericin B prior to this work.